

World Journal of *Clinical Cases*

World J Clin Cases 2020 May 26; 8(10): 1756-2065



GUIDELINES

- 1756 French Spine Surgery Society guidelines for management of spinal surgeries during COVID-19 pandemic
Prost S, Charles YP, Allain J, Barat JL, d'Astorg H, Delhaye M, Eap C, Zairi F, Guigui P, Ilharreborde B, Meyblum J, Le Huec JC, Lonjon N, Lot G, Hamel O, Riouallon G, Litrico S, Tropiano P, Blondel B, the French Spine Surgery Society

OPINION REVIEW

- 1763 Needs and concerns of patients in isolation care units - learnings from COVID-19: A reflection
Fan PEM, Aloweni F, Lim SH, Ang SY, Perera K, Quek AH, Quek HKS, Ayre TC

REVIEW

- 1767 Prophylactic and therapeutic roles of oleanolic acid and its derivatives in several diseases
Sen A
- 1793 Macrophage regulation of graft-vs-host disease
Hong YQ, Wan B, Li XF

MINIREVIEWS

- 1806 Antiphospholipid syndrome and its role in pediatric cerebrovascular diseases: A literature review
Sarecka-Hujar B, Kopyta I
- 1818 Remotely monitored telerehabilitation for cardiac patients: A review of the current situation
Batalik L, Filakova K, Batalikova K, Dosbaba F
- 1832 Keystone design perforator island flap in facial defect reconstruction
Lim SY, Yoon CS, Lee HG, Kim KN

ORIGINAL ARTICLE**Clinical and Translational Research**

- 1848 Cross electro-nape-acupuncture ameliorates cerebral hemorrhage-induced brain damage by inhibiting necroptosis
Cai GF, Sun ZR, Zhuang Z, Zhou HC, Gao S, Liu K, Shang LL, Jia KP, Wang XZ, Zhao H, Cai GL, Song WL, Xu SN

Retrospective Study

- 1859 Evaluation of ischemic lesions after carotid artery stenting with diffusion-weighted imaging
Beyhan M, Acu B, Gökçe E, Firat MM
- 1871 Transjugular intrahepatic portosystemic shunt and splenectomy are more effective than endoscopic therapy for recurrent variceal bleeding in patients with idiopathic noncirrhotic portal hypertension
He FL, Qi RZ, Zhang YN, Zhang K, Zhu-Ge YZ, Wang M, Wang Y, Jia JD, Liu FQ

- 1878** Liglipatin for treatment of type 2 diabetes mellitus with early renal injury: Efficacy and impact on endogenous hydrogen sulfide and endothelial function
Zhang J, Du YL, Zhang H, Sui H, Hou WK
- 1887** Outcomes of patients with pelvic leiomyosarcoma treated by surgery and relevant auxiliary diagnosis
Sun Q, Yang X, Zeng Z, Wei X, Li KZ, Xu XY
- 1897** Defecation function and quality of life in patients with slow-transit constipation after colectomy
Tian Y, Wang L, Ye JW, Zhang Y, Zheng HC, Shen HD, Li F, Liu BH, Tong WD
- 1908** Risk factors, incidence, and morbidity associated with antibiotic-associated diarrhea in intensive care unit patients receiving antibiotic monotherapy
Zhou H, Xu Q, Liu Y, Guo LT
- Observational Study**
- 1916** Serum von Willebrand factor for early diagnosis of lung adenocarcinoma in patients with type 2 diabetes mellitus
Zhou YY, Du X, Tang JL, Wang QP, Chen K, Shi BM
- 1923** Four-microRNA signature for detection of type 2 diabetes
Yan LN, Zhang X, Xu F, Fan YY, Ge B, Guo H, Li ZL

CASE REPORT

- 1932** Isolated colonic neurofibroma, a rare tumor: A case report and review of literature
Ghoneim S, Sandhu S, Sandhu D
- 1939** Helmet-based noninvasive ventilation for acute exacerbation of chronic obstructive pulmonary disease: A case report
Park MH, Kim MJ, Kim AJ, Lee MJ, Kim JS
- 1944** Appendectomy in patient with suspected COVID-19 with negative COVID-19 results: A case report
Kim C, Kim JK, Yeo IH, Choe JY, Lee JE, Kang SJ, Park CS, Kwon KT, Hwang S
- 1950** T4 cervical esophageal cancer cured with modern chemoradiotherapy: A case report
Lee CC, Yeo CM, Ng WK, Verma A, Tey JC
- 1958** Lumbar disc rehydration in the bridged segment using the BioFlex dynamic stabilization system: A case report and literature review
Li YC, Feng XF, Pang XD, Tan J, Peng BG
- 1966** Traditional investigation and management for recurrent hemarthrosis after total knee arthroplasty: A case report
Geng X, Li Y, He X, Tian H

- 1973** Positron emission tomography/computed tomography findings of multiple cystic lymphangiomas in an adult: A case report
Sun MM, Shen J
- 1979** Heterotopic pancreas adenocarcinoma in the stomach: A case report and literature review
Xiong Y, Yue X, Jin DD, Wang XY
- 1988** Early-onset refractory diarrhea due to immune dysregulation, polyendocrinopathy, enteropathy, X-linked syndrome associated with a novel mutation in the *FOXP3* gene: A case report
Su N, Chen C, Zhou X, Ma GD, Chen RL, Tian C
- 1995** Tuberous sclerosis complex presenting as primary intestinal lymphangiectasia: A case report
Lin WH, Zhang ZH, Wang HL, Ren L, Geng LL
- 2001** Gilbert's syndrome coexisting with hereditary spherocytosis might not be rare: Six case reports
Kang LL, Liu ZL, Zhang HD
- 2009** Effective combined therapy for pulmonary epithelioid hemangioendothelioma: A case report
Zhang XQ, Chen H, Song S, Qin Y, Cai LM, Zhang F
- 2016** Unexplained huge liver infarction presenting as a tumor with bleeding: A case report
Wang FH, Yang NN, Liu F, Tian H
- 2023** Rare recurrent gallstone ileus: A case report
Jiang H, Jin C, Mo JG, Wang LZ, Ma L, Wang KP
- 2028** Treating severe periodontitis with staged load applied implant restoration: A case report
Wang SH, Ni WC, Wang RF
- 2038** Cryptococcal pneumonia in a human immunodeficiency virus-negative patient: A case report
Jiang XQ, Zhang YB
- 2044** Ileocecal intussusception caused by two different tumors - which is the culprit lesion? A case report
Fan WF, Ma G, Li GC, Long J, Xu YH, Guo KJ, Liu Z
- 2050** Robot-assisted retroperitoneal laparoscopic excision of perirenal vascular tumor: A case report
Zhang C, Fu B, Xu S, Zhou XC, Cheng XF, Fu WQ, Wang GX
- 2056** Successful use of plasma exchange in fulminant lupus myocarditis coexisting with pneumonia: A case report
Xing ZX, Yu K, Yang H, Liu GY, Chen N, Wang Y, Chen M

ABOUT COVER

Editorial Board Member of *World Journal of Clinical Cases*, Preet M Chaudhary, MD, PhD, Professor, Department of Medicine, Jane Anne Nohl Division of Hematology and Center for the Study of Blood Diseases, University of Southern California, Los Angeles, CA 90033, United States

AIMS AND SCOPE

The primary aim of *World Journal of Clinical Cases (WJCC, World J Clin Cases)* is to provide scholars and readers from various fields of clinical medicine with a platform to publish high-quality clinical research articles and communicate their research findings online.

WJCC mainly publishes articles reporting research results and findings obtained in the field of clinical medicine and covering a wide range of topics, including case control studies, retrospective cohort studies, retrospective studies, clinical trials studies, observational studies, prospective studies, randomized controlled trials, randomized clinical trials, systematic reviews, meta-analysis, and case reports.

INDEXING/ABSTRACTING

The *WJCC* is now indexed in PubMed, PubMed Central, Science Citation Index Expanded (also known as SciSearch®), and Journal Citation Reports/Science Edition. The 2019 Edition of Journal Citation Reports cites the 2018 impact factor for *WJCC* as 1.153 (5-year impact factor: N/A), ranking *WJCC* as 99 among 160 journals in Medicine, General and Internal (quartile in category Q3).

RESPONSIBLE EDITORS FOR THIS ISSUE

Responsible Electronic Editor: *Ji-Hong Liu*
 Proofing Production Department Director: *Xiang Li*
 Responsible Editorial Office Director: *Jin-Lei Wang*

NAME OF JOURNAL

World Journal of Clinical Cases

ISSN

ISSN 2307-8960 (online)

LAUNCH DATE

April 16, 2013

FREQUENCY

Semimonthly

EDITORS-IN-CHIEF

Dennis A Bloomfield, Bao-Gan Peng, Sandro Vento

EDITORIAL BOARD MEMBERS

<https://www.wjnet.com/2307-8960/editorialboard.htm>

PUBLICATION DATE

May 26, 2020

COPYRIGHT

© 2020 Baishideng Publishing Group Inc

INSTRUCTIONS TO AUTHORS

<https://www.wjnet.com/bpg/gerinfo/204>

GUIDELINES FOR ETHICS DOCUMENTS

<https://www.wjnet.com/bpg/GerInfo/287>

GUIDELINES FOR NON-NATIVE SPEAKERS OF ENGLISH

<https://www.wjnet.com/bpg/gerinfo/240>

PUBLICATION ETHICS

<https://www.wjnet.com/bpg/GerInfo/288>

PUBLICATION MISCONDUCT

<https://www.wjnet.com/bpg/gerinfo/208>

ARTICLE PROCESSING CHARGE

<https://www.wjnet.com/bpg/gerinfo/242>

STEPS FOR SUBMITTING MANUSCRIPTS

<https://www.wjnet.com/bpg/GerInfo/239>

ONLINE SUBMISSION

<https://www.f6publishing.com>

French Spine Surgery Society guidelines for management of spinal surgeries during COVID-19 pandemic

Solène Prost, Yann Philippe Charles, Jérôme Allain, Jean-Luc Barat, Henri d'Astorg, Manuel Delhaye, Christophe Eap, Fahed Zairi, Pierre Guigui, Brice Ilharreborde, Jean Meyblum, Jean-Charles Le Huec, Nicolas Lonjon, Guillaume Lot, Olivier Hamel, Guillaume Riouallon, Stéphane Litrico, Patrick Tropiano, Benjamin Blondel, the French Spine Surgery Society

ORCID number: Solène Prost (0000-0002-3500-0655); Yann Philippe Charles (0000-0002-0606-211X); Jérôme Allain (0000-0003-2406-9398); Jean-Luc Barat (0000-0003-0917-8959); Henri d'Astorg (0000-0001-9980-8664); Manuel Delhaye (0000-0002-2334-1882); Christophe Eap (0000-0002-3343-1320); Fahed Zairi (0000-0003-4158-8798); Pierre Guigui (0000-0002-7004-1006); Brice Ilharreborde (0000-0002-7245-8366); Jean Meyblum (0000-0002-8937-4812); Jean-Charles Le Huec (0000-0002-0463-6706); Nicolas Lonjon (0000-0003-2983-9582); Guillaume Lot (0000-0001-5926-2732); Olivier Hamel (0000-0002-4188-3896); Guillaume Riouallon (0000-0003-4499-621X); Stéphane Litrico (0000-0002-2475-3651); Patrick Tropiano (0000-0003-3908-1314); Benjamin Blondel (0000-0001-8896-5277).

Author contributions: All authors wrote the guidelines; Prost S, Blondel B, Charles YP and Tropiano P wrote the draft; and all authors revised the manuscript.

Conflict-of-interest statement: No conflicts of interest are reported for this study.

Open-Access: This article is an open-access article that was selected by an in-house editor and fully peer-reviewed by external reviewers. It is distributed in

Solène Prost, Patrick Tropiano, Benjamin Blondel, Aix-Marseille Université, APHM, CNRS, ISM, CHU Timone, Unité de Chirurgie Rachidienne, Marseille 13005, France

Yann Philippe Charles, Service de Chirurgie du Rachis, Hôpitaux Universitaires de Strasbourg, Strasbourg 67200, France

Jérôme Allain, Institut Parisien du dos, Paris 75005, France

Jean-Luc Barat, Service de Neurochirurgie, Hôpital privé Clairval – Ramsay santé, Marseille 13009, France

Henri d'Astorg, Unité de Chirurgie du Rachis, Centre Orthopédique Santy, Lyon 69008, France

Manuel Delhaye, Centre Francilien du dos, Versailles 78000, France

Christophe Eap, CHU Reims, Hôpital Maison Blanche, Neurochirurgie, Reims 51100, France

Fahed Zairi, Hôpital Privé Le Bois Ramsay Santé, Lille 59000, France

Pierre Guigui, Hôpital Européen Georges-Pompidou HEGP, Paris 75015, France

Brice Ilharreborde, Service de Chirurgie Orthopédique Pédiatrique, CHU Robert Debré, AP-HP, Université de Paris, Paris 75019, France

Jean Meyblum, Service de Chirurgie Orthopédique, Groupe Hospitalier Paris Saint-Joseph, Paris 75014, France

Jean-Charles Le Huec, Polyclinique Bordeaux Nord Aquitaine, Bordeaux 33300, France

Nicolas Lonjon, Service de Neurochirurgie, Hôpital Gui de Chauviac, Montpellier 34090, France

Guillaume Lot, Hôpital - Fondation Rothschild, Service de Neurochirurgie, Paris 75019, France

Olivier Hamel, Clinique Des Cèdres Service de Neurochirurgie, Château D'Alliez, Cornebarrieu 31700, France

Guillaume Riouallon, Hôpital Paris Saint-Joseph, Paris 75014, France

Stéphane Litrico, Unité de Chirurgie Rachidienne, Hôpital Pasteur 2, CHU de Nice, Nice 06001, France

Corresponding author: Benjamin Blondel, MD, PhD, Professor, Spine Unit, Aix-Marseille

accordance with the Creative Commons Attribution NonCommercial (CC BY-NC 4.0) license, which permits others to distribute, remix, adapt, build upon this work non-commercially, and license their derivative works on different terms, provided the original work is properly cited and the use is non-commercial. See: <http://creativecommons.org/licenses/by-nc/4.0/>

Manuscript source: Invited manuscript

Received: April 16, 2020

Peer-review started: April 16, 2020

First decision: April 24, 2020

Revised: April 27, 2020

Accepted: May 16, 2020

Article in press: May 16, 2020

Published online: May 26, 2020

P-Reviewer: Sun T

S-Editor: Wang JL

L-Editor: A

E-Editor: Qi LL



Université, APHM, CNRS, ISM, CHU Timone, Unité de Chirurgie Rachidienne, 264 rue Saint Pierre, Marseille 13005, France. benjamin.blondel@ap-hm.fr

Abstract

Since the outbreak of coronavirus disease 2019 (COVID-19) in December 2019 in China, various measures have been adopted in order to attenuate the impact of the virus on the population. With regard to spine surgery, French physicians are devoted to take place in the national plan against COVID-19, the French Spine Surgery Society therefore decided to elaborate specific guidelines for management of spinal disorders during COVID-19 pandemic in order to prioritize management of patients. A three levels stratification was elaborated with Level I: Urgent surgical indications, Level II: Surgical indications associated to a potential loss of chance for the patient and Level III: Non-urgent surgical indications. We also report French experience in a COVID-19 cluster region illustrated by two clinical cases. We hope that the guidelines formulated by the French Spine Surgery Society and the experience of spine surgeons from a cluster region will be helpful in order optimizing the management of patients with urgent spinal conditions during the pandemic.

Key words: COVID-19; Spine; Surgery; Guidelines; Organization; Cluster region

©The Author(s) 2020. Published by Baishideng Publishing Group Inc. All rights reserved.

Core tip: Coronavirus disease 2019 (COVID-19) pandemic led to a large reorganization of health systems. French Spine Surgery Society established guidelines for management of spinal disorders during COVID-19 pandemic in order to prioritize management of patients.

Citation: Prost S, Charles YP, Allain J, Barat JL, d'Astorg H, Delhay M, Eap C, Zairi F, Guigui P, Ilharreborde B, Meyblum J, Le Huec JC, Lonjon N, Lot G, Hamel O, Riouallon G, Litrico S, Tropiano P, Blondel B, the French Spine Surgery Society. French Spine Surgery Society guidelines for management of spinal surgeries during COVID-19 pandemic. *World J Clin Cases* 2020; 8(10): 1756-1762

URL: <https://www.wjgnet.com/2307-8960/full/v8/i10/1756.htm>

DOI: <https://dx.doi.org/10.12998/wjcc.v8.i10.1756>

INTRODUCTION

Since the outbreak of coronavirus disease 2019 (COVID-19) in December 2019 in China, a worldwide dissemination of the virus has been reported, leading on March 11, 2020 to a declaration of pandemic situation by the World Health Organization^[1]. In France, the sanitary response is based on the ORSAN REB plan^[2] with two goals: Management of COVID-19 patients and virus containment. Due to an active circulation of the severe acute respiratory syndrome coronavirus 2 (SARS-CoV-2) in France, the decision was made to activate Phase 3 of the plan on March 14, 2020, which included a graduate response of the sanitary system in order to attenuate the impact of the virus on the population. Besides from complete mobilization of sanitary resources and standard precautions against viruses, national lockdown was decided on March 17, 2020. Since this date, elective surgeries have been postponed in order to avoid potential unnecessary use of intensive care unit resources.

With regard to spine surgery, French physicians are devoted to take place in the national plan against COVID-19 with various actions such as screening and triage of patients or direct help in intensive care units. However, spine surgeons also have to take care (with a restricted access to operating theaters) of patients with various spinal conditions. The French Spine Surgery Society therefore decided to elaborate specific guidelines for management of spinal disorders during COVID-19 pandemic in order to prioritize management of patients.

FRENCH SPINE SURGERY SOCIETY GUIDELINES

The actual sanitary crisis led to a massive mobilization of sanitary system towards intensive care units and management of COVID-19 patients. This unstable period of time is therefore drastically reducing the possibility for surgical procedures. Furthermore, social distancing measures limit outpatient's visits or hospitalizations.

Common spinal procedures were then classified in three groups according to emergency criteria.

Level I: Urgent surgical indications

(1) Cervical or lumbar radiculopathy with acute motor deficit; (2) Disc herniation with cauda equina syndrome; (3) Spinal epidural hematoma; (4) Septic conditions including epidural abscess; (5) Spinal fractures with neurologic deficit; and (6) Spinal tumors (metastases) with neurologic deficit.

Of note, these conditions that require urgent procedures would be performed according to each structure's possibilities, including a potential transfer of patients to another center if the initial structure's capacities are overloaded. The surgical strategy should favor the least invasive approach whenever possible, in order to reduce hospitalization length of stay and the need for postoperative intensive care.

Level II: Surgical indications associated to a potential loss of chance for the patient

(1) Radiculopathy with hyperalgesia (requiring hospitalization); (2) Cervical myelopathy with rapidly progressive neurologic signs; (3) Unstable vertebral fracture without neurologic deficit; and (4) Unstable spine tumor without neurologic deficit.

These procedures need to be scheduled in a reasonable delay according to each structure's possibilities, which include potential transfer of patients to another center if the initial structure's capacities are overloaded. Similarly to urgent indications, the surgical strategy will favor less invasive approach if possible, in order to reduce the length of hospital stay and the need for intensive care postoperatively.

Level III: Non-urgent surgical indications

(1) Degenerative spinal conditions without neurologic deficit: Chronic radiculopathy, discopathy, degenerative spondylolisthesis, spinal canal stenosis with neurogenic claudication; (2) Spinal deformities (scoliosis and kyphosis of any etiology); and (3) Revision surgery related to previous instrumentation failure without instability or neurologic deficit.

For these indications, surgical procedures should be postponed to a later date that will depend on the pandemic evolution and necessary time for health structures to go back to normal activities.

It is important to note that this 3 levels list reported here is not exhaustive and the surgical and anesthesiologist teams must analyze together each clinical situation that requires surgery. Furthermore, these guidelines need to be taken into account in the light of the pandemic evolution and its consequences on each health structure. Some regional particularities due to large COVID-19 clusters and a high need for intensive care unit beds must also be considered to select patients eligible for surgery.

Every patient eligible for a spinal surgical procedure during the COVID-19 pandemic should also be informed of the potential risk of contamination during hospitalization.

ORGANIZATION IN A COVID-19 CLUSTER REGION

The degree of emergency of spinal surgical indications highly depends on human resources (*i.e.* intensive care and anesthesiology medical and paramedical staff) as well as the availability of mechanical ventilation. In COVID-19 cluster regions, post-anesthesia care units and/or operative rooms might have been turned into intensive care units, thus resulting in limited availability for operated patients. Furthermore, pathways of remaining operating theaters need to be divided into a COVID+ sector and a COVID- sector. In case of COVID+ theaters, a specific protocol needs to be applied. During the preparation phase, the anesthesiologist and nurse work in the theater, whereas the surgical team prepares the required devices and implants outside the theater. Whenever possible, the surgical team should be reduced to a minimum (surgeon and scrub nurse). A second scrub nurse stays outside to provide additional devices if required. After surgery, the patient might be extubated and immediate postoperative care should be provided in the operating theater as post-operative care units might not be accessible. If one of these units remains operational, it should be allocated to COVID- patients. The operated COVID patient will be directly transferred from the theater to a dedicated COVID hospitalization ward. When the patient has

left the operating theater, cleaning of the room should only be performed after one hour, as a high concentration of SARS-CoV-2 virus might still be present in the air. These considerations lead to very limited access to urgent surgical procedures in COVID-19 patients, which needs to be taken into account preoperatively by the surgeon when formulating a surgical indication.

From a medical standpoint, if one of the urgent surgical indications listed above is considered, one should take into account that a COVID-19 patient with mild or moderate respiratory symptoms might quickly deteriorate between day 5 and 10 of the disease. Therefore, COVID-19 patients should only be operated after the critical time point of 10-14 d, once respiratory recovery is clearly demonstrated. Two cases of COVID-19 patients might illustrate the unusual strategy of treating spinal fractures.

Case 1

A 56-year-old male was admitted to the emergency room after falling from a roof while working. His past medical history included hypertension and a prostate cancer. He presented back pain. The neurologic exam was normal. He was coughing without evidence of dyspnea. His body temperature was 37.9 °C. He was tested positive for COVID-19 by polymerase chain reaction. A chest X-ray was carried out, showing no major opacity. An additional computed tomography (CT)-scan performed because of suspected spinal trauma evidenced COVID-19 typical thoracic signs of peripheral ground glass opacities (Figure 1). The CT further evidenced a vertebral compression fracture of L1 without significant posterior wall involvement, thus classifying the fracture as stable and without risk for neurologic complications (Figure 2). Since the patient presented a compensated respiratory function, he was confined at home. The L1 fracture was treated conservatively although a significant vertebral body collapse was present. A secondary operation might be carried out once the patient is free of symptoms and the OR and postoperative care unit availability have improved.

Case 2

A 71-year-old female with diffuse idiopathic skeletal hyperostosis fell and was admitted to the emergency room. Her past medical history included hypertension and diabetes type 2. She was febrile (38.6 °C) and presented with dyspnea. The polymerase chain reaction was positive for COVID-19 and her chest X-ray showed moderate bilateral opacities. A CT-scan was performed, showing an unstable non-neurologic T7-T8 fracture (Figure 3). Furthermore images of a COVID-19 typical thoracic CT-scan with bilateral ground glass opacities were present (Figure 4). A first line treatment of the COVID-19 respiratory distress syndrome was considered. A secondary operation was indicated after 16 days once the respiratory function had improved (SatO₂ 95%), since ambulation was impossible because of the highly unstable fracture. A cement augmented percutaneous instrumentation T5-T10 was performed (Figure 5) and the patient was transferred to a specific surgical COVID-19 unit for postoperative care. A postoperative X-ray control apart from intraoperative fluoroscopy was avoided in order to limit any possible contact of the patient with other patients and staff at the radiologic department. She was discharged and confined after 5 d at home, once she was able to walk and her respiratory symptoms had returned to normal. Ambulatory care by a nurse was continued at home.

DISCUSSION

In such an unstable period of time, everyday practice needs to be completely reinvented for every medical area. Emergency and intensive care specialists are currently on the first line of the crisis according to the important number of patients that require hospitalization in intensive care. As reported by Zangrillo *et al*^[3] about the Italian experience, fast and large reshaping of intensive care units has been a priority in France and in many other countries. Concerning operative rooms, many adaptations are also necessary with specific isolated rooms for COVID+ patients and a need for perfect coordination between all healthcare professionals^[4,5].

Spine surgeons might not be the first physicians concerned by management of COVID-19 patients, but, similarly to others surgeons they can actively take part in the common crisis response by helping in many ways other departments of the hospital. They are also responsible for the organization of spinal care during the pandemic within a globally tight organization^[6]. According to Zou *et al*^[7] the first step of management is related to screening for COVID-19 symptoms and triage of the patients that would require a surgical procedure. The next step is to develop guidelines for spinal surgical indications according to emergency criteria, and then eventually to the surgical procedures with all needed precautions.

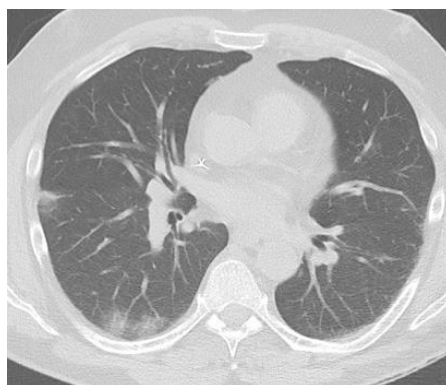

Figure 1 Chest computed tomography-scan revealing coronavirus disease 2019 typical thoracic signs of peripheral ground glass opacities.

CONCLUSION

We hope that the guidelines formulated by the French Spine Surgery Society and the experience of spine surgeons from a cluster region will be helpful in order optimizing the management of patients with urgent spinal conditions during the pandemic. It is also important to note that with confinement of the population, a drastic decrease of urgent cases have been noted in France (trauma and degenerative). This may also be related to an apprehension of patients towards potential COVID infection in health structures and difficulties to reach a physician for appointment. Finally, we also have to prepare the end of the crisis and this 3 levels list will be modulate according to pandemic evolution. Supplementary protection devices will be needed for patients and physicians and adapted pathways will be necessary for COVID- and COVID+ patients in order to prevent second wave effect.

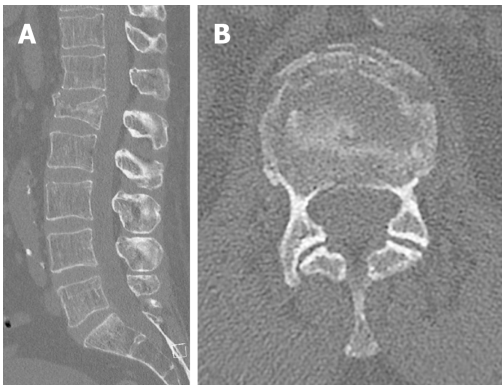

Figure 2 Spine computed tomography scan. A: Sagittal view; B: Axial view. The images showed that the stable vertebral compression L1 fracture without significant posterior wall involvement. A conservative treatment was carried out.



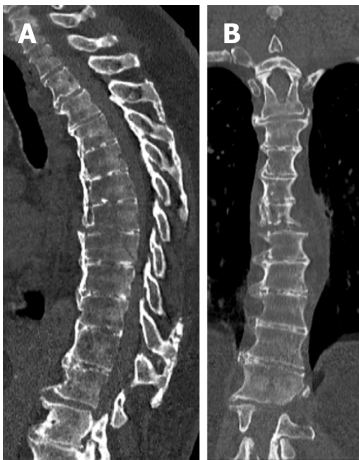

Figure 3 Sagittal and coronal spine computed tomography scan showing an unstable non-neurologic T7-T8 fracture on ankylosing spine. A: Sagittal; B: Coronal.



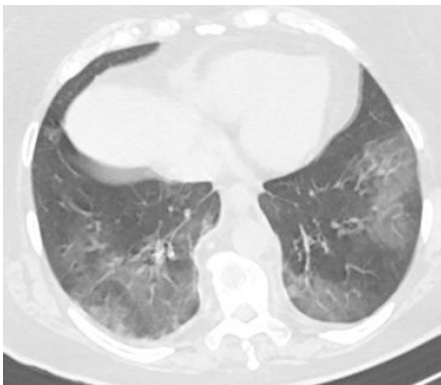

Figure 4 Coronavirus disease 2019 typical thoracic computed tomography-scan with bilateral ground glass opacities.

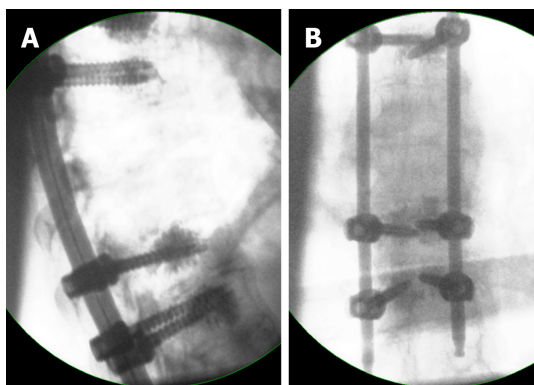

Figure 5 Intra-operative lateral and anteroposterior fluoroscopic control after T5-T10 cement augmented percutaneous posterior fixation. A: Intra-operative lateral; B: Anteroposterior.

REFERENCES

- 1 **World Health Organization.** WHO Director-General's opening remarks at the media briefing on COVID-19. Available from: <https://www.who.int/dg/speeches>
- 2 **Ministère des Solidarités et de la Santé.** PRÉPARATION AU RISQUE ÉPIDÉMIQUE Covid-19. Available from: https://solidarites-sante.gouv.fr/IMG/pdf/guide_methodologique_covid-19.pdf
- 3 **Zangrillo A,** Beretta L, Silvani P, Colombo S, Scandroglio AM, Dell'Acqua A, Fominskiy E, Landoni G, Monti G, Azzolini ML, Monaco F, Oriani A, Belletti A, Sartorelli M, Pallanch O, Saleh O, Sartini C, Nardelli P, Lombardi G, Morselli F, Squizzato T, Frontera A, Ruggeri A, Scotti R, Assanelli A, Dagna L, Rovere-Querini P, Castagna A, Scarpellini P, Di Napoli D, Ambrosio A, Ciceri F, Tresoldi M. Fast reshaping of intensive care unit facilities in a large metropolitan hospital in Milan, Italy: facing the COVID-19 pandemic emergency. *Crit Care Resusc* 2020 [PMID: 32227819]
- 4 **Wong J,** Goh QY, Tan Z, Lie SA, Tay YC, Ng SY, Soh CR. Preparing for a COVID-19 pandemic: a review of operating room outbreak response measures in a large tertiary hospital in Singapore. *Can J Anaesth* 2020; **67**: 732-745 [PMID: 32162212 DOI: 10.1007/s12630-020-01620-9]
- 5 **Coccolini F,** Perrone G, Chiarugi M, Di Marzo F, Ansaloni L, Scandroglio I, Marini P, Zago M, De Paolis P, Forfori F, Agresta F, Puziello A, D'Ugo D, Bignami E, Bellini V, Vitali P, Petrini F, Pifferi B, Corradi F, Tarasconi A, Pattonieri V, Bonati E, Tritapepe L, Agnoletti V, Corbella D, Sartelli M, Catena F. Surgery in COVID-19 patients: operational directives. *World J Emerg Surg* 2020; **15**: 25 [PMID: 32264898 DOI: 10.1186/s13017-020-00307-2]
- 6 **Ross SW,** Lauer CW, Miles WS, Green JM, Christmas AB, May AK, Matthews BD. Maximizing the Calm before the Storm: Tiered Surgical Response Plan for Novel Coronavirus (COVID-19). *J Am Coll Surg* 2020 [PMID: 32240770 DOI: 10.1016/j.jamcollsurg.2020.03.019]
- 7 **Zou J,** Yu H, Song D, Niu J, Yang H. Advice on Standardized Diagnosis and Treatment for Spinal Diseases during the Coronavirus Disease 2019 Pandemic. *Asian Spine J* 2020; **14**: 258-263 [PMID: 3222720 DOI: 10.31616/asj.2020.0122]



Published by Baishideng Publishing Group Inc
7041 Koll Center Parkway, Suite 160, Pleasanton, CA 94566, USA
Telephone: +1-925-3991568
E-mail: bpgoffice@wjgnet.com
Help Desk: <https://www.f6publishing.com/helpdesk>
<https://www.wjgnet.com>

